athology Section

Pancytopenia in Multiple Myeloma- An Enigma: Our Experience from Tertiary Care Hospital

HANAGANAHALLI B SRIDEVI¹, SHARADA RAI², POOJA K SURESH ³, MELUDURGAMUTT S SOMESH⁴, JESSICA MINAL⁵

ABSTRACT

Introduction: Multiple myeloma is a plasma cell neoplasm that is characterized by clonal proliferation of malignant plasma cell in the bone marrow along with M-protein in the serum and/or urine. Pancytopenia as a initial presentation of multiple myeloma is quite unusual. We are presenting a case series having pancytopenia as the presenting complaint.

Materials and Methods: A retrospective study was conducted for a period of 30 months, wherein all the cases of multiple myeloma presenting with pancytopenia were included. The complete blood picture, peripheral smear examination, bone marrow aspirate & protein electrophoresis of all the cases were reviewed & analysed.

Results: During the study period, 10 cases presented with pancytopenia with a mean age of 66.3 years (range: 59-72 years) at presentation with male: female ratio being 8:2. Fatigue and weakness was the most common symptom (100%) & average ESR was 104 mm/hour. High-resolution serum electrophoresis, showed a dense, sharp to wide M band in the gamma globulin region. Bone marrow plasma cell percentage was increased with an average of 63.1%. Bone marrow biopsy correlation was obtained in 100% cases.

Conclusion: Diagnosing multiple myeloma, presenting as pancytopenia requires a high degree of suspicion to avoid delay in initiation of treatment.

Keywords: Plasma cell neoplasm, Clonal proliferation, Initial presentation

INTRODUCTION

Multiple myeloma (MM) is a bone marrow based multifocal plasma cell neoplasm associated with M-protein in the serum and/or urine and accounts for approximately 10% of all haematological malignancies [1]. It is the second most common haematological malignancy [2]. The disease spans a clinical spectrum from asymptomatic to aggressive forms due to deposition of abnormal immunoglobulin chains in tissues [1]. The diagnosis is established by a proper correlation of clinical history, physical findings, laboratory and radiological evaluation followed by confirmation with bone marrow findings. MM usually presents with anaemia, but pancytopenia as a presenting symptom of MM is unusual [2,3]. Here, we share our experience of ten cases of MM presenting as pancytopenia, and as such resulting in a prolonged work up of the patients before initializing the treatment.

MATERIALS AND METHODS

In this retrospective study, cases which were diagnosed as multiple myeloma in the haematology department of Kasturba Medical College, Mangalore for a period of 30 months were collected. The complete blood picture, peripheral smear examination, bone marrow aspirate & protein electrophoresis of all the cases were reviewed. Cases of MM presenting with pancytopenia were included in the study. The inclusion criteria for pancytopenia was haemoglobin < 10gm/dl, total leucocyte count < 4000 cells/cumm and platelet count <1.5 lacs cells/cumm. Chemotherapy induced pancytopenia in known cases of myeloma were excluded from the study.

The clinical information and investigations were obtained from medical and laboratory archives. Laboratory variables analysed were haemoglobin, total leukocyte count, differential leukocyte count, platelet count, mean corpuscular volume (MCV), mean corpuscular haemoglobin (MCH) and mean corpuscular haemoglobin concentration (MCHC). The reticulocyte count & reticulocyte production index (RPI) were calculated for all the cases. Erythrocyte sedimentation rate (ESR) was estimated by Westergren's method. Ethical clearance has been taken from institutional ethics board.

RESULTS

During the study period, a total of 10 cases presented with pancytopenia. The mean age at presentation was 66.3 years (range: 59-72 years) with male: female ratio being 8:2. These patients presented to the outpatient clinic with non-specific symptoms; fatigue and weakness being the most common symptom (100%) and pallor being the most common sign (100%). Other presenting features were fever (4 cases, 40%), loss of appetite (3 cases, 30%), bone pain (2 cases, 20%) and loss of weight (1 case, 10%). Common infectious diseases like malaria and dengue were excluded in all the cases.

Average ESR was 104mm/hour. The mean values of haemoglobin, total leucocyte count and platelet count were 7.7mg/dl, 2898cells/mm³ and 68,200cells/mm³ respectively [Table/Fig-1].

Imaging studies revealed lytic lesions of bone [Table/Fig-2a and 2b]. The peripheral smears reviewed showed normocytic normochromic anaemia with anisocytosis. Rouleaux formation was evident in 90% of cases [Table/Fig-2c and 2d]. Blood urea nitrogen and serum creatinine were increased.

Case	Age (years)	Sex	Hb(gm/dl)	TLC cells/ mm³	Platelet count cells/mm³	ESR	BM plasma cell %
1	68	F	10	3140	71,000	120	62
2	70	М	7	2630	1,03,000	100	74
3	72	М	8.2	3670	75,000	82	61
4	71	М	7.7	1220	18,000	124	78
5	59	F	9.4	3530	1,23,000	160	48
6	68	М	8.6	3750	56,000	110	63
7	61	М	5.3	2980	1,11,000	116	56
8	66	М	8.6	3760	53,000	140	69
9	65	М	3.5	2000	16,000	88	52
10	62	М	7.7	2300	54,000	68	68

[Table/Fig-1]: Age & sex characteristics, Haemoglobin, TLC, Platelet count, ESR & bone marrow plasma cell percentage among the multiple myeloma cases

High-resolution serum electrophoresis, which was done in all cases, showed a dense, sharp to wide M band in the gamma globulin region. A 24-hour urinalysis by protein electrophoresis revealed positive urine Bence Jones protein in 100% cases. Bone marrow aspirations were hypercellular. Bone marrow plasma cell percentage was increased with an average of 63.1% [Table/Fig-2e and 2f]. Bone marrow biopsy correlation was obtained in 100% cases.

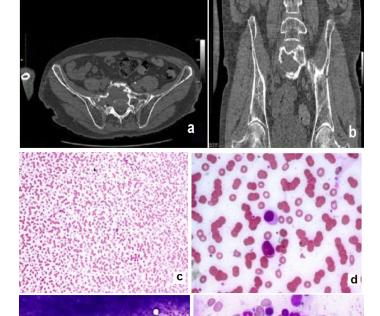

[Table/Fig-2a-f]: a,b) Axial & coronal bone window CT images of pelvis at S1 level shows generalized osteopenia with multiple small punched out cortical & intramedullary lytic lesions involving left iliac bone & neck of left femur. Evidence of large well defined lytic lesion with adjacent areas of cortical breach involving S1 vertebral body & adjacent right sacral ala; c) Peripheral smear showing pancytopenia with significant rouleuxing & an occasional plasma cell. [Leishman stain, 400x]; d-f) Bone marrow aspirate showing high cellularity with increased number of plasma cells; e) binucleate plasma cells; & f) atypical plasma cells. [Leishman stain, 40x, 100x, 400x]

DISCUSSION

According to World Health Organization (WHO), plasma cell myeloma, multiple myeloma or myelomatosis is a disease characterized by clonal proliferation of plasma cells in the bone marrow, which leads to suppression of normal haematopoiesis, destruction of bone, renal failure and recurrent infections [1].

The International Myeloma Working Group criteria is used for establishing the diagnosis of multiple myeloma that includes signs of end-organ damage such as hypercalcaemia, renal insufficiency, anaemia or bone lesions [2].

Anaemia is a common initial presentation in myeloma patients but in more advanced cases, thrombocytopenia and neutropenia may also develop leading to pancytopenia [3]. In such advance cases with unusual presentations, high index of suspicion aided by specific and reliable laboratory examinations including morphology are required for diagnosis and also to evaluate its aggressiveness and extent [4]. Pancytopenia in multiple myeloma may be attributed to several reasons. Most often it is due to the plasma cell proliferation replacing normal haematopoietic cells. Other causes include fasligand mediated apoptosis or cytokine-mediated bone marrow failure or even renal failure induced erythropoietin deficiency [5].

In this study, we emphasize diagnostic challenges of multiple myeloma manifesting as pancytopenia on initial presentation. The study also highlights the impact of morphology on the diagnostic and prognostic approach to MM with emphasis on the planning and monitoring of appropriate chemotherapy.

Myeloma is a disease which predominantly affects middle-aged and elderly persons. The median age of distribution is around 70 years [6]. The mean age of the patients of multiple myeloma who presented with pancytopenia in our study was 66.3 years with male predominance. The presenting symptoms were non-specific in nature such as weakness, fatigability, recurrent infections and sometimes bone pain [3]. Most of these non-specific symptoms were due to cytopenias secondary to suppression of haematopoiesis [3]. The extent of organ involvement, severity of complications, drug sensitivity and therefore the clinical course differed widely among patients [4]. Subramainain et al., has reported bone pain and fatigue as the most common presenting symptoms [7]. In our study, weakness and easy fatigability was seen in 100% cases but only 20% cases presented with bone pain.

Anaemia in myeloma and plasma cell percentage in the marrow are directly related to each other. As stated by Tsuchiya et al., the absence of anaemia is considered as one of the favourable prognostic factor in the long term survival of myeloma patients [7-9].

Most myeloma patients exhibit a tendency to bleed during their disease course. The incidence of abnormal bleeding is higher in more advanced phases, although it may be an early manifestation. The severity of bleeding in these patients may vary from petechiae to exsanguinations [1]. Even though bleeding manifestation is a well-known feature of myeloma, its pathogenesis has remained obscure. The proposed aetiologic factors often suggested have been; 1) the presence of abnormal plasma proteins impairing normal coagulation; and 2) deficient clot retraction, of unstated cause [10].

In present study, mean values of haemoglobin, total leucocyte count and platelet count were 7.7g/dl, 2898/cumm and 68,200/cumm respectively. A study conducted by Subramanian et al., [7] reported pancytopenia in 9% of multiple myeloma patients; however they also reported 71% of patients having haemoglobin of $<\!8.5g/dL$ and thrombocytopenia of $<\!1,00,000/cumm$ in 16.4% cases. In our study, peripheral smear showed rouleaux formation in 90% of cases which was in concordance with Subramanian et al., [7].

Bone marrow aspirates and biopsies were hypercellular with suppressed normal haematopoiesis and plasma cell proliferation. Ninety percent cases, showed a plasma cell percentage of >50% in the bone marrow aspirate which correlated with other studies [4]. In contrast to aspirate, the bone marrow biopsy showed >50% of plasma cells in all ten cases. Terpstra et al., Singhalet al., and Pich et al., have stated that biopsy tends to show a higher percentage of plasma cell infiltrate compared to aspirate [9,11,12]. A large study conducted by Weinzierl AP et al., demonstrated 10% or more clonal plasma cells in 96% of patients [13]. The patterns of plasma cell infiltration in the bone marrow biopsy were diffuse, nodular, and interstitial and mixed in 60%, 10%, 20% and 10% respectively.

On reviewing the large series reports and studies dealing with MM, it was found that a detailed analysis of pancytopenia in multiple myeloma has not been done. Rather, many studies on pancytopenia have reported MM as one of its cause [7,9]. In this study, we have analysed the haematological parameters, bone marrow findings and the plasma cell percentage in those patients presenting with pancytopenia.

MM patients are generally treated with alkylating agents, but, when associated with pancytopenia, these patients will require a mandatory addition of dexamethasone in order to avoid the haematopoietic stem cell damage by alkylating agents [14].

CONCLUSION

Presentation of multiple myeloma as pancytopenia is not uncommon. An elderly patient with non-specific complaints and a raised ESR is the usual presentation in multiple myeloma. The presence of pancytopenia may be misleading in such cases and hence may be a cause for delay in the diagnosis and treatment. A differential of myeloma must be thought of in elderly patients with pancytopenia as it can be easily diagnosed by bone marrow examination and quantitative serum protein electrophoresis.

REFERENCES

- [1] Mckenna RW, Kyle RA, Kuehl WM, Gragan TM, Harris NL, Coupland RW. Plasma cell neoplasms. In: Swerdlow SH, Campo E, Harris NL, Jaffe ES, Pileri SA, Stein H, Theile J, Vardiman JW (eds). World health Organisation Classification of Tumors of Haematopoietic and Lymphoid Tissues. Lyon: IARC Press; 2008. pp. 200-13.
- [2] International Myeloma Working Group. Criteria for the classification of monoclonal gammopathies, multiple myeloma and related disorders: a report of The International Myeloma Working Group. Br J Haematol. 2003;121:749-57.
- [3] Multiple myeloma and related disorders. In: Barbara BJ, Clark DM, Wilkins BS (eds). Bone marrow pathology, 4th ed. Oxford: Wiley Blackwell; 2009. pp. 332-59.

- [4] Bartl R, Frisch B. Clinical significance of bone marrow biopsy and plasma cell morphology in MM and MGUS. Pathol Biol. 1999;47:158-68.
- [5] Medhi K, Kalita D, Chopra A, Anand M, Raina V, Kumar R. Multiple myeloma presenting with coexisting severe marrow hypoplasia. *Indian J Pathol Microbiol*. 2008;51:543-45.
- [6] Smith A, Wisloff F, Samson D. The UK forum, Nordic Myeloma Study Group and British Committee for Standards in Haematology. Guidelines on the diagnosis and management of multiple myeloma. Br J Haematol. 2005:132;410-51.
- [7] Subramanian R, Basu D, Dutta TK. Prognostic significance of bone marrow histology in multiple myeloma. *Indian J Cancer*. 2009;46:40-45.
- [8] Tsuchiya J, Murakami H, Kanoh T, Kosaka M, Sezaki T, Mikuni C. Ten-year survival and prognostic factors in multiple myeloma. Br J Haematol. 1994;87:832-34.
- [9] Pich A, Chiusa L, Marmont F, Navone R. Risk groups of myeloma patients by histologic pattern and proliferative activity. Am J Surg Pathol. 1997;21:339-47.
- [10] James TN, Monto RW, Rebuck JW. Thrombocytopenia and abnormal bleeding in multiple myeloma. Ann Intern Med. 1953;39:1281-87.
- [11] Terpstra WE, Lokhorst HM, Blomjous F, Meuwissen OJ, Dekker AW. Comparison of plasma cell infiltration in bone marrow biopsies and aspirates in patients with multiple myeloma. *Br J Haematol*. 1992;82:46-49.
- [12] Singhal N, Singh T, Singh ZN, Shome DK, Gaiha M. Histomorphology of multiple myeloma on bone marrow biopsy. *Indian J Pathol Microbiol*. 2004;47:359-63.
- [13] Weinzierl AP, Arber DA. The differential diagnosis and bone marrow evaluation of New-onset Pancytopenia. Am J Clin Pathol. 2013;139:9-29.
- [14] Reece DE. Management of multiple myeloma: The changing landscape. Blood Rev. 2007;21:301-14.

PARTICULARS OF CONTRIBUTORS:

- 1. Assistant Professor, Department of Pathology, Kasturba Medical College, Mangalore, Manipal University, India.
- 2. Associate Professor, Department of Pathology, Kasturba Medical College, Mangalore, Manipal University, India.
- 3. Assistant Professor, Department of Pathology, Kasturba Medical College, Mangalore, Manipal University, India.
- 4. Associate Professor, Department of Anatomy, Srinivas Institute of Medical Sciences & Research Centre, Mukka, Mangalore, India.
- 5. Assistant Professor, Department of Pathology, Kasturba Medical College, Mangalore, Manipal University, India.

NAME, ADDRESS, E-MAIL ID OF THE CORRESPONDING AUTHOR:

Dr. Pooja K Suresh,

Assistant Professor, Department of Pathology, Kasturba Medical College, Light House Hill Road,

Manipal University, Mangalore 575001, India.

E-mail: puja4444@gmail.com

FINANCIAL OR OTHER COMPETING INTERESTS: None.

Date of Submission: Jan 01, 2015
Date of Peer Review: May 01, 2015
Date of Acceptance: Aug 12, 2015

Date of Publishing: Nov 01, 2015